

**Presenting problem/clinical history**

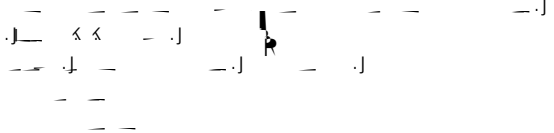
**Discussion of nursing intervention**

Care of the patient

**Positioning**



**Table 3 (continued). Radiographic images of the spine and their appraisal**

| View        | Radiograph | Film appraisal   |
|-------------|------------|--|
| VD cervical |            | <p><b>Positioning</b></p>  |
|             |            |  |
|             |            |  |

## Conclusion